

PennHIP Report

Referring Veterinarian: Dr Patrick McHale	Clinic Name: Seneca Trail Animal Hospital
Email: mjones@senecatrailanimalhospital.com	Clinic Address: 809 N Jefferson St. Lewisburg, WV 24901
	Phone:
	Fax:

Patient Information

Client: Ward, Jaime	Tattoo Num:
Patient Name: Red Baron By Desgin	Patient ID: 32497
Reg. Name: RED BARON BY DESIGN	Registration Num: PR28859901
PennHIP Num: 220092	Microchip Num: 956000018664904
Species: Canine	Breed: STANDARD POODLE
Date of Birth: 22 Sep 2023	Age: 23 months
Sex: Male	Weight: 27.8 lbs/12.6 kgs
Date of Study: 20 Aug 2025	Date Submitted: 20 Aug 2025
Date of Report: 21 Aug 2025	

Findings

Distraction Index (DI): Right DI = 0.37, Left DI = 0.48.
 Osteoarthritis (OA): **No radiographic evidence of OA for either hip.**
 Cavitation/Other Findings: No cavitation present.

Interpretation

Distraction Index (DI): The laxity ranking is based on the hip with the greater laxity (larger DI). In this case the DI used is 0.48.

OA Risk Category: The DI is between 0.31 and 0.49. This patient is at mild risk for hip OA.

Distraction Index Chart:



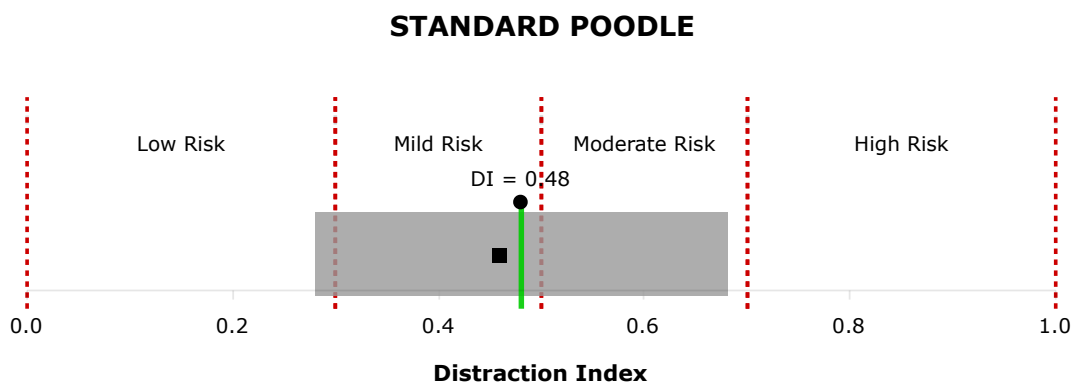

BREED STATISTICS: This interpretation is based on a cross-section of 6915 canine patients of the STANDARD POODLE breed in the AIS PennHIP database. The gray strip represents the central 90% range of DIs (0.28 - 0.68) for the breed. The breed average DI is 0.46 (solid square). The patient DI is the solid circle (0.48).

SUMMARY: The degree of laxity (DI = 0.48) falls within the central 90% range of DIs for the breed. This amount of hip laxity places the hip at a mild risk to develop hip OA. **No radiographic evidence of OA for either hip.**